



## PRELIMINARY ANATOMICAL REVIEW

On the 30<sup>th</sup> of November 2018 this Forensic Pathologist, Dr. Roger A. Mitchell Jr. MD was asked by the family of **Emantic F. Bradford Jr.** to perform a Preliminary Anatomical Review on their loved one.

**Name:** Emantic F. Bradford Jr.

**Date of Birth:** June 18, 1997

**Date of Death:** November 22, 2018

The purpose of this review is to provide the family with general information surrounding the injuries responsible for his death.

The review required an in-person conference meeting with Dr. Gregory Davis MD Chief Medical Examiner of the Jefferson County Medical Examiner located at 1515 6<sup>th</sup> Avenue South, Birmingham AL 35233 on 11/30/18. This forensic pathologist reviewed all medicolegal death investigation photographs from the scene of death as well as all the medical examiner autopsy photographs.

In addition to the in-person conference at the local medical examiners office, this forensic pathologist directly observed the body of **Emantic F. Bradford Jr** at Mullins Funeral Home located at 2345 Bush Blvd. Birmingham 35208 on 11/30/18.

The following findings are to be provided only to family for their intended purposes:

### EVIDENCE OF INJURIES

There are three (3) gunshot wounds of the head, neck, and torso. The order that these injuries are described are not intended to establish a specific order of occurrence.

- A. Gunshot Wound of the Head
  - a. Entrance: back of the right-side of the head
  - b. Wound Track: Skin, soft-tissue, skull, brain
  - c. Exit: left forehead (face)
  - d. Direction: back to front, right to left, and slightly upward
- B. Gunshot Wound of the Neck
  - a. Entrance: right side of back of the neck (at the base)
  - b. Wound Track: Skin, Soft tissue, vertebral bone, right tonsil (throat)
  - c. Recovered: bullet recovered from right-side of the throat
    - i. Viewed on post-mortem radiograph (X-ray)
  - d. Direction: back to front, steeply upward
- C. Gunshot Wound of the Back
  - a. Entrance: right side of the back at the hip
  - b. Wound Track: Skin, soft-tissue, hip bone, abdominal contents, abdominal wall
  - c. Recovered: bullet recovered from midline of the abdominal wall
    - i. Viewed on post-mortem radiograph (X-ray)
  - d. Direction: Back to front, right to left, and upward

**There is a laceration of the right side of the face at the eyebrow consistent with falling face forward on the right side of the head.**


***The directions are based upon the body in normal anatomical position – See diagrams***

**The Cause of Death is Gunshot Wound of the Head. Manner of Death is Homicide.**

*The findings contained in this brief review are preliminary and are subject to change upon full review of all available information.*

Roger A. Mitchell Jr. MD 11/30/2018

  
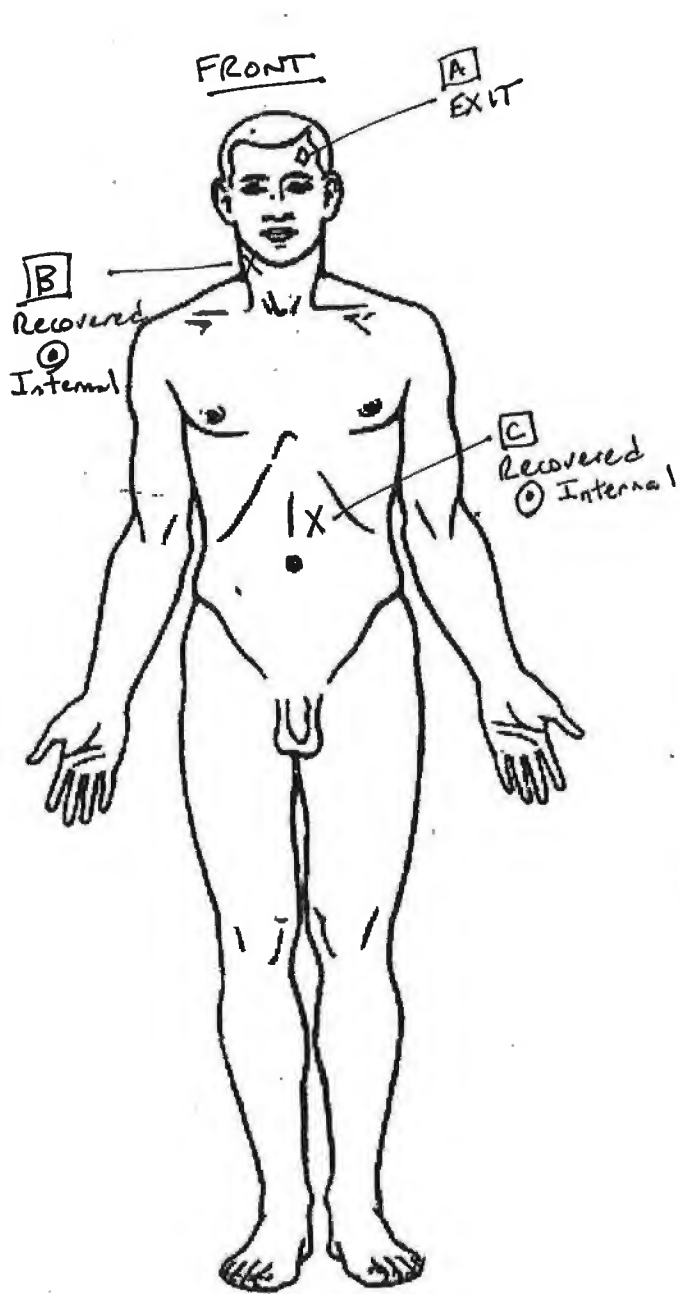

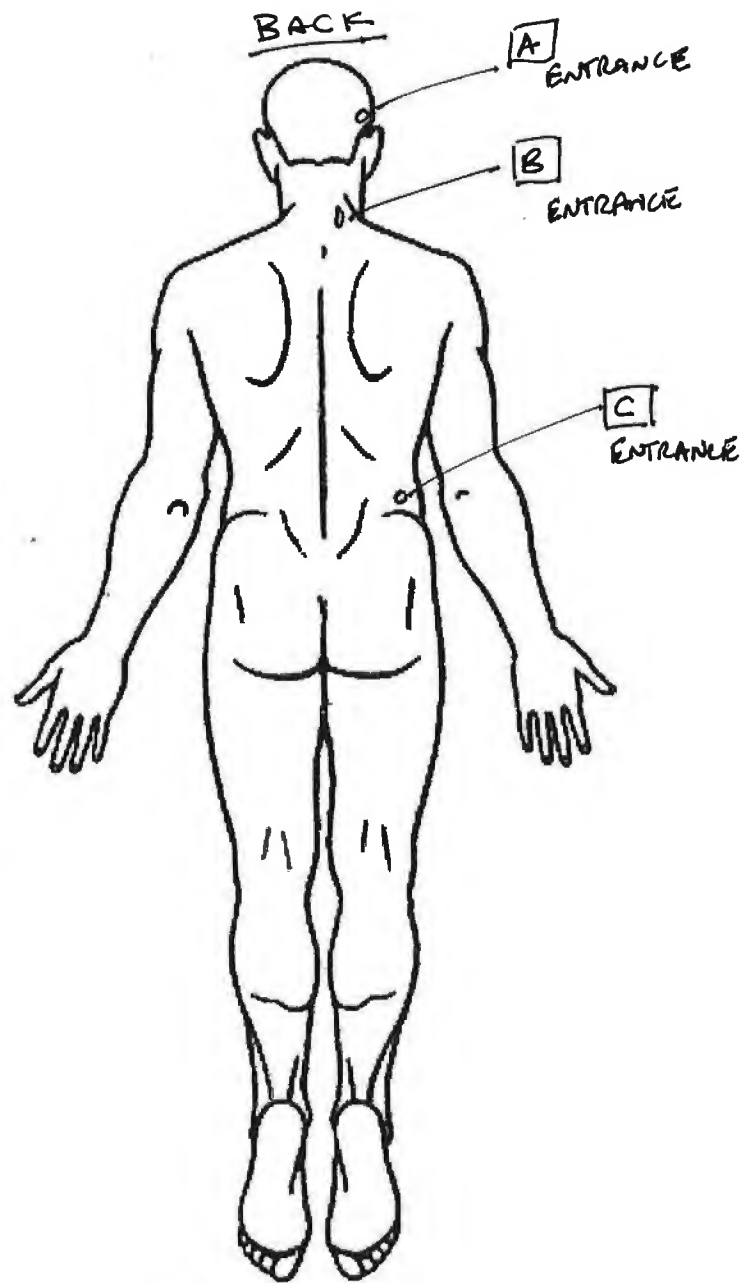

11/30/18

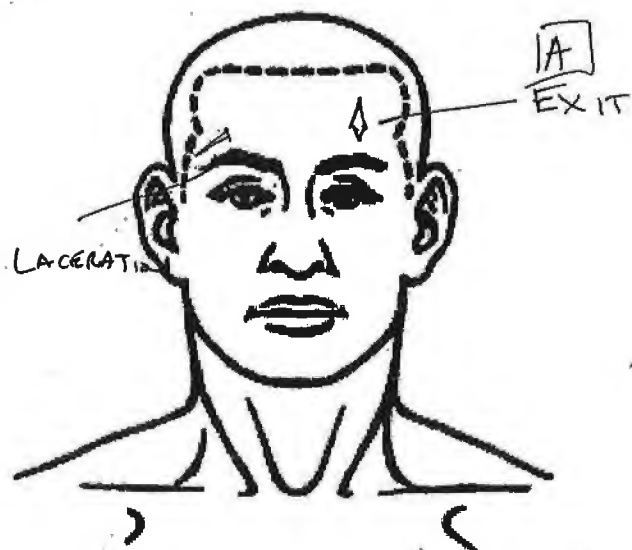

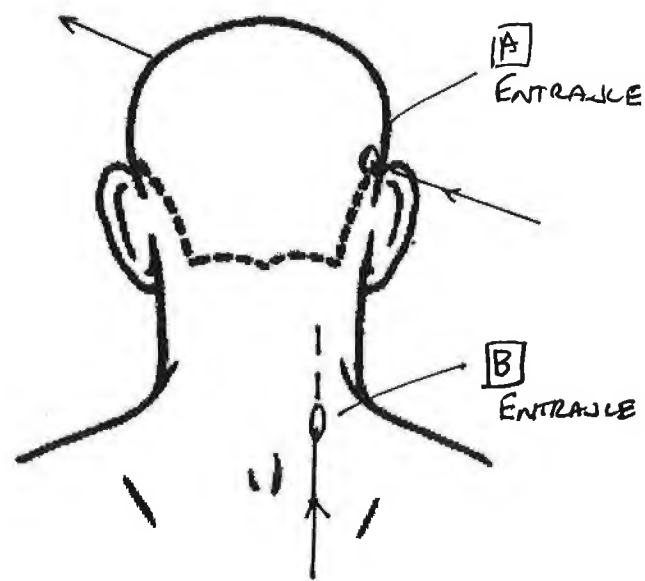

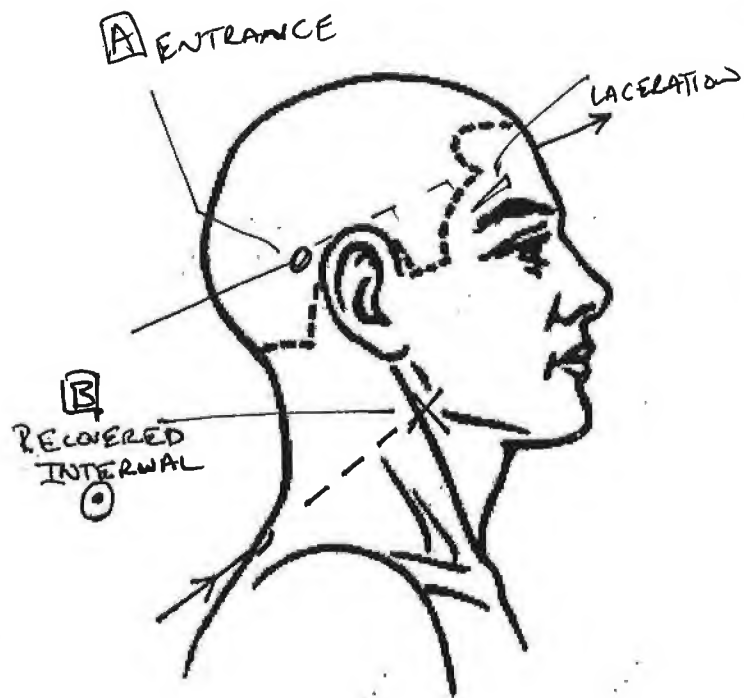

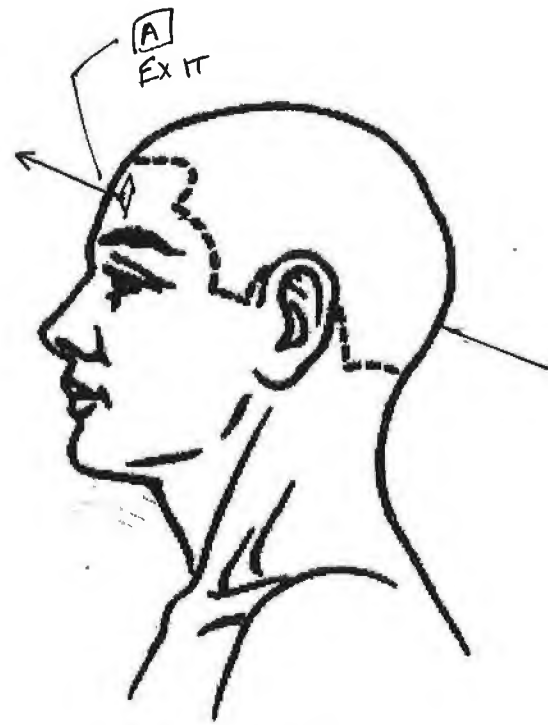

Signature  
11/30/18

RIGHT



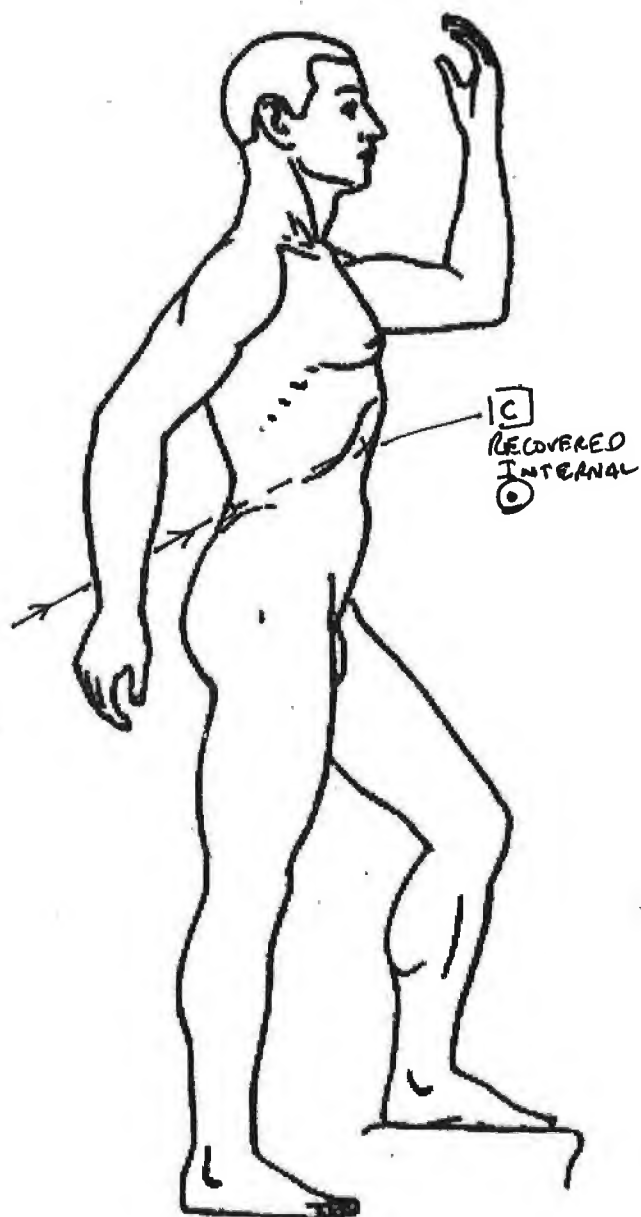

LEFT



  
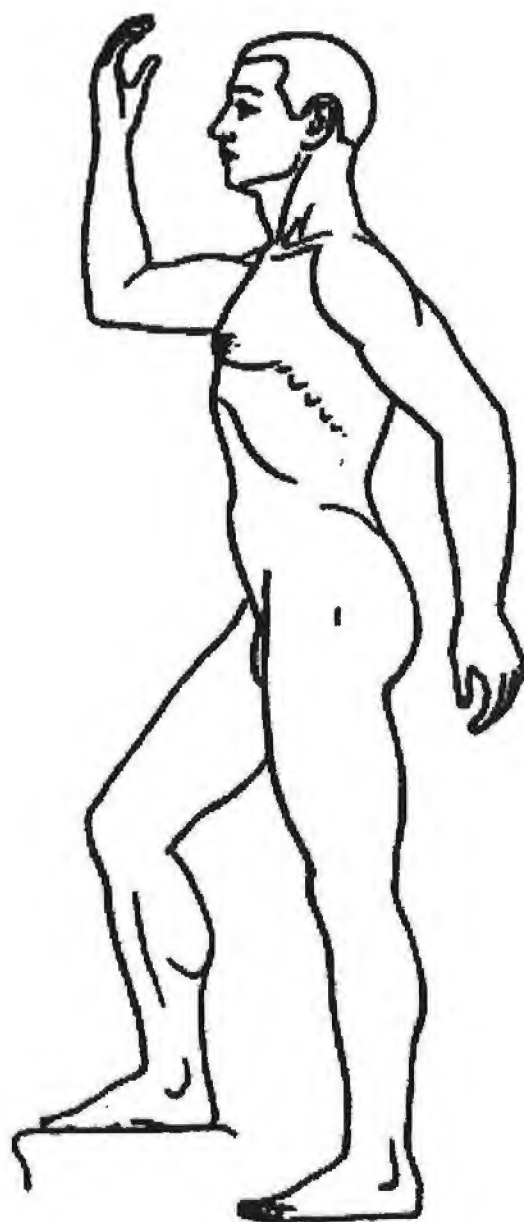

11/30/18